DR VIJAYALAXMI

08/10/2021 15:06:07

67 Years

Female

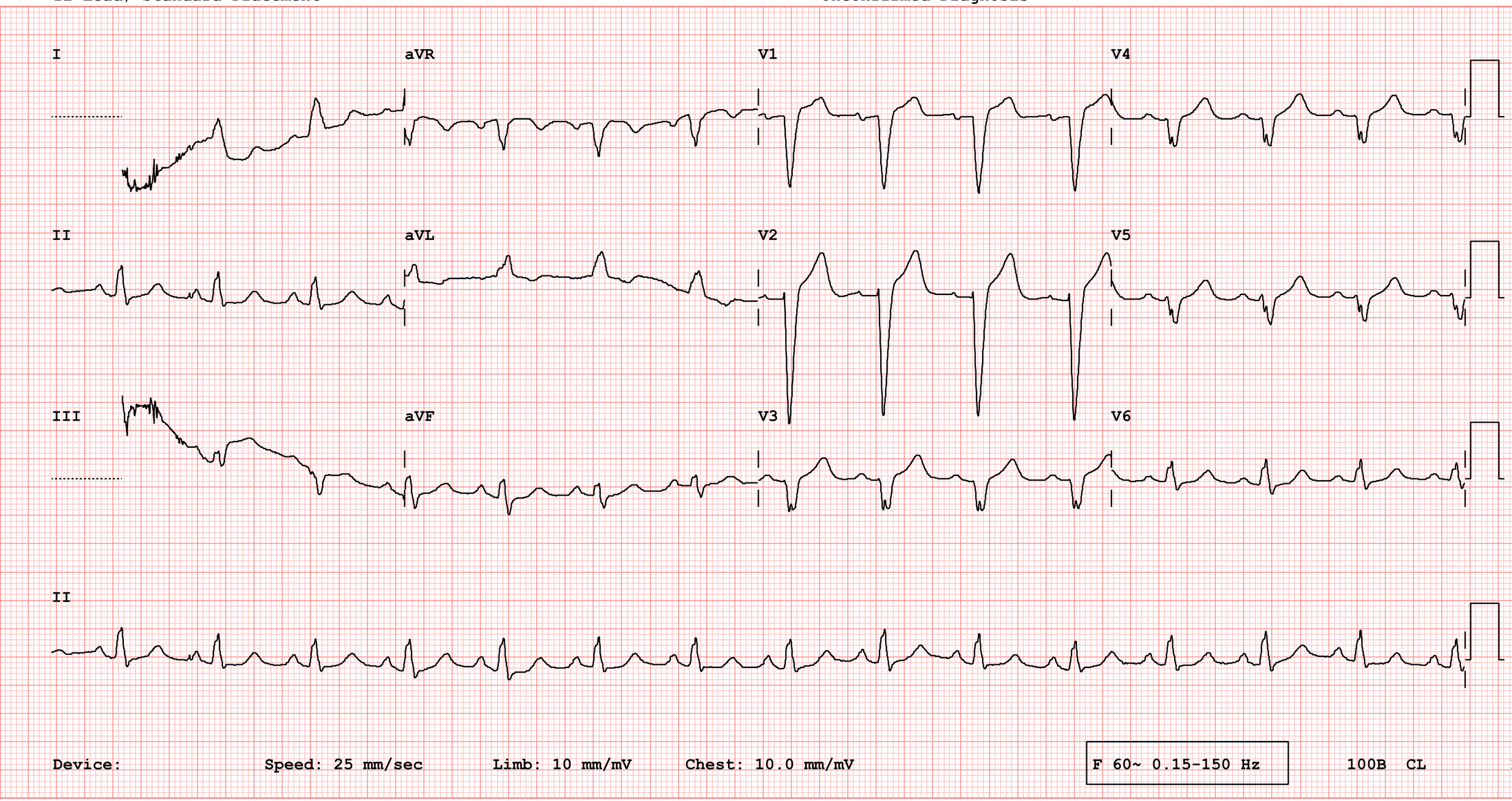
SRINIVASA HEART CENTRE,HNK,WGL.

Rate	89	. SINUS RHYTHM	normal P axis, V-rate 50- 99
RR	674	. LEFT BUNDLE BRANCH BLOCK	QRSd>120, broad/notched R
PR	164		
QRSD	127		
QT	388		
QTcB	473		
QTcF	443		
--AXIS--			
P	68		
QRS	6		
T	76		

- ABNORMAL ECG -

12 Lead; Standard Placement

Unconfirmed Diagnosis



Device:

Speed: 25 mm/sec

Limb: 10 mm/mV

Chest: 10.0 mm/mV

F 60~ 0.15-150 Hz

100B CL

P?